

2025

KARNATAKA RADIOLOGY EDUCATION PROGRAM

SPOTTERS

Name the sign ?



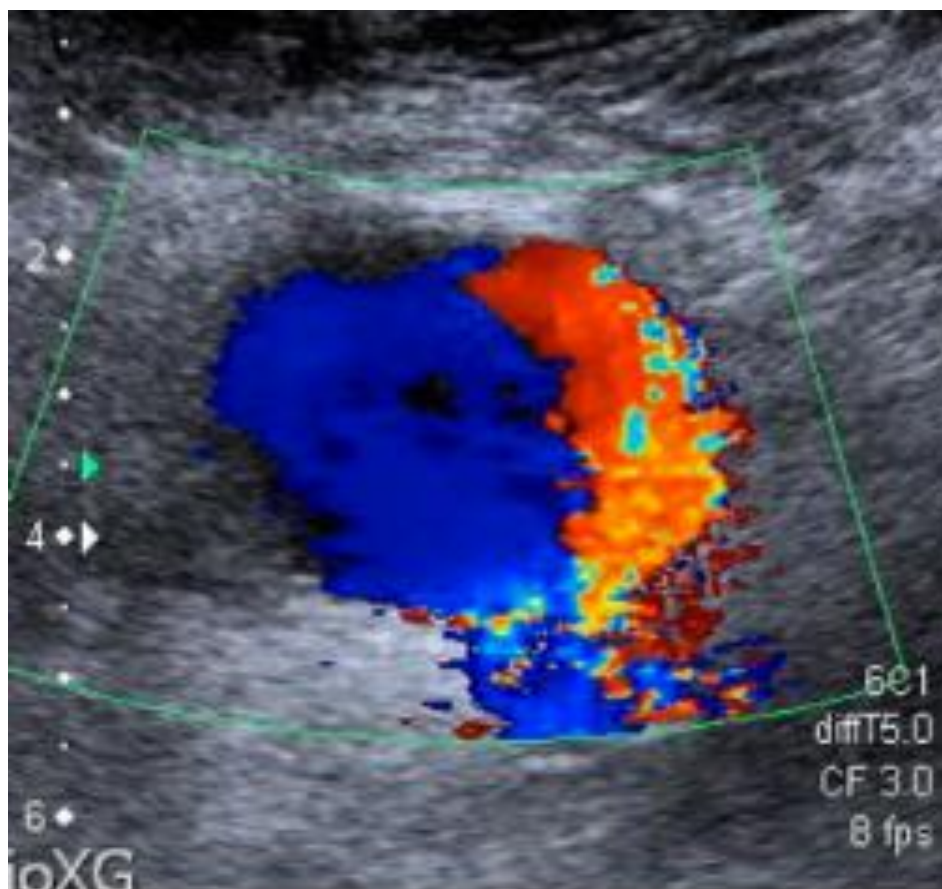

- Ying yang sign
- Seen in aneurysm / pseudoaneurysm



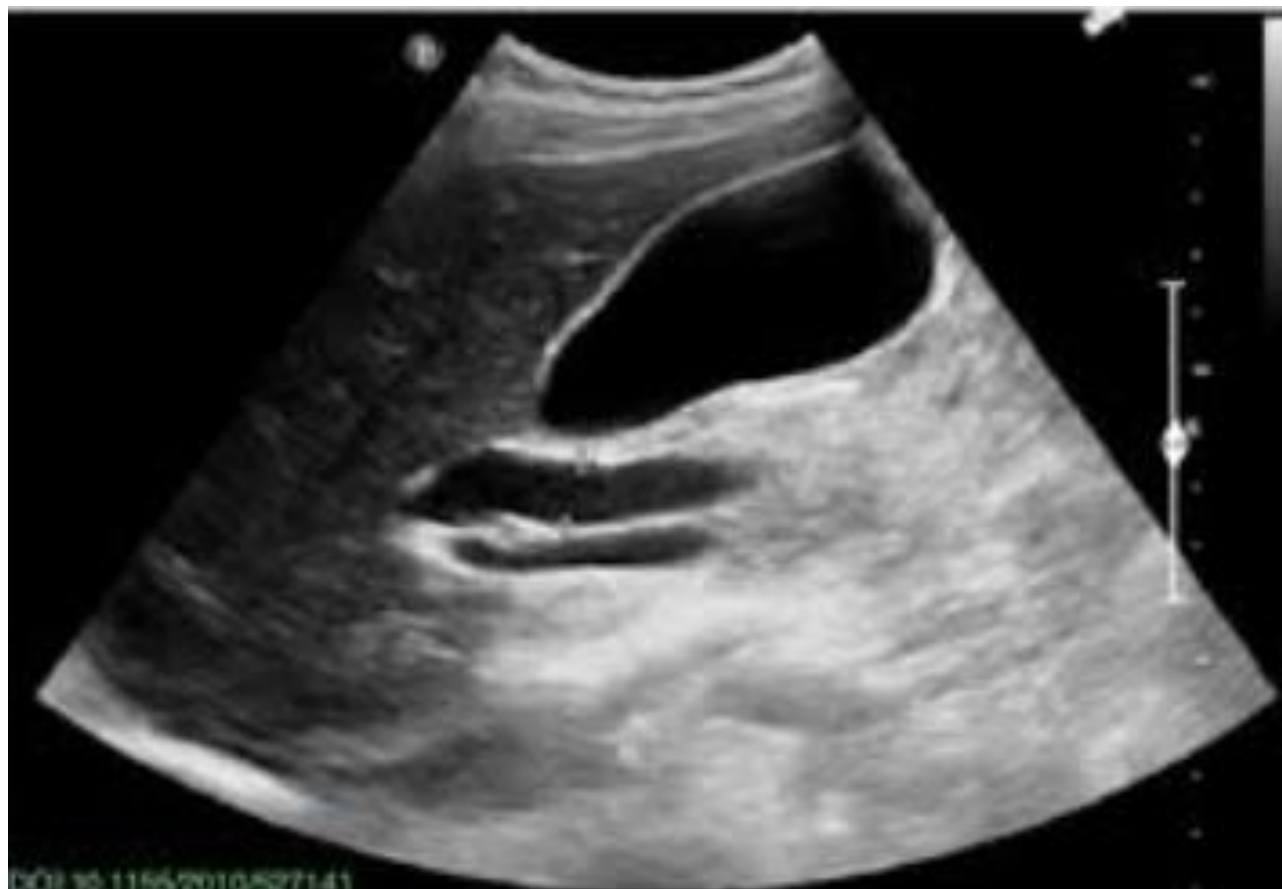

- Double barrel sign
- Choledocholithiasis (mc), CA pancreas-head



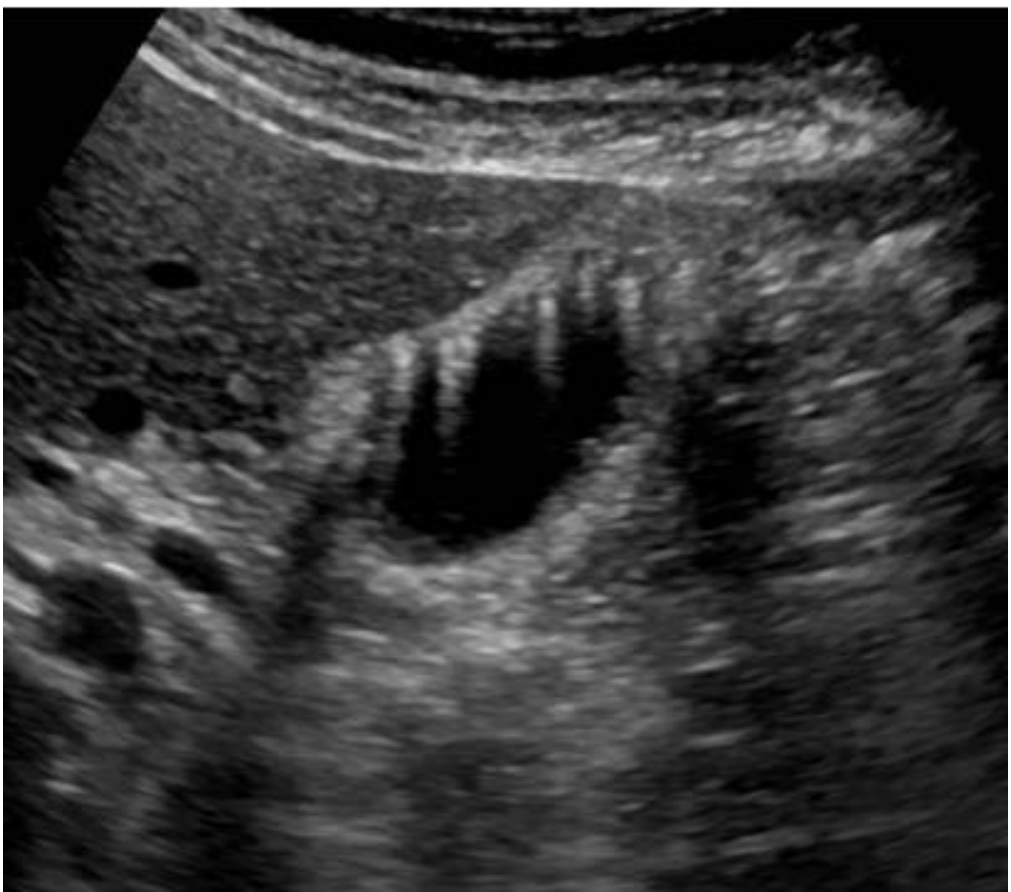

- Comet tail artefact

Adenomyomatosis of GB (if focal GB wall thickening)

Cholesterolosis (no wall thickening)



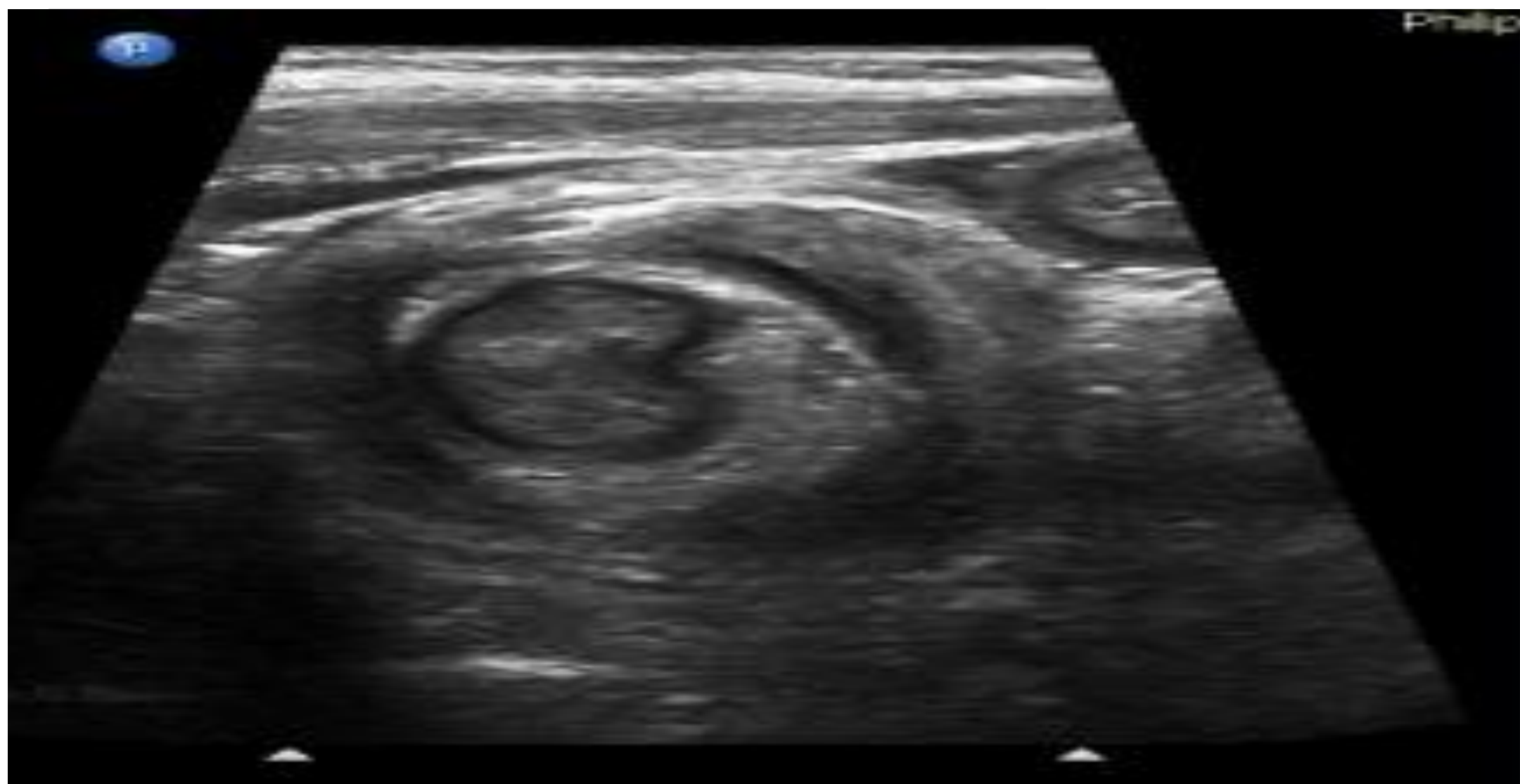

- Target sign
- Intussusception



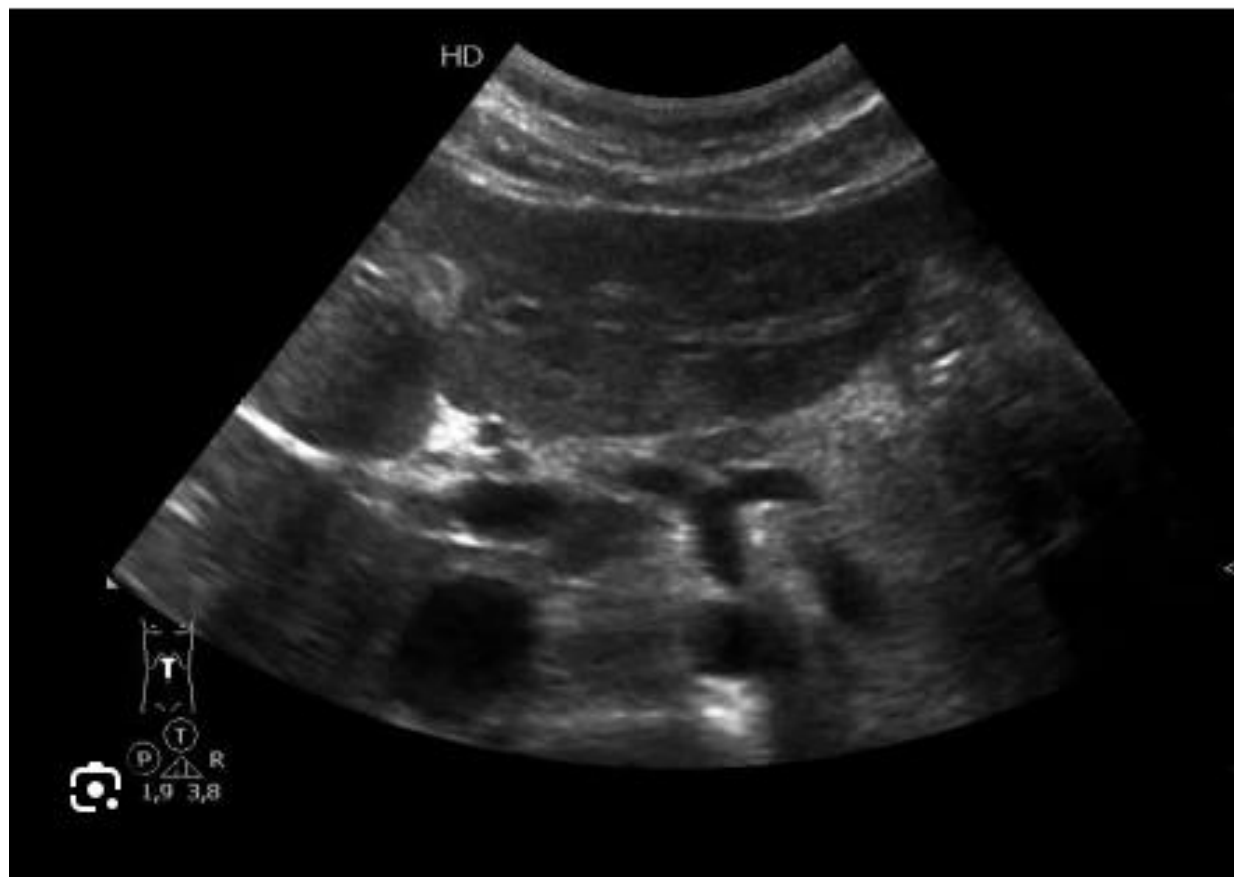

- Sea gull sign
- Celiac trunk bifurcating into CHA & splenic artery



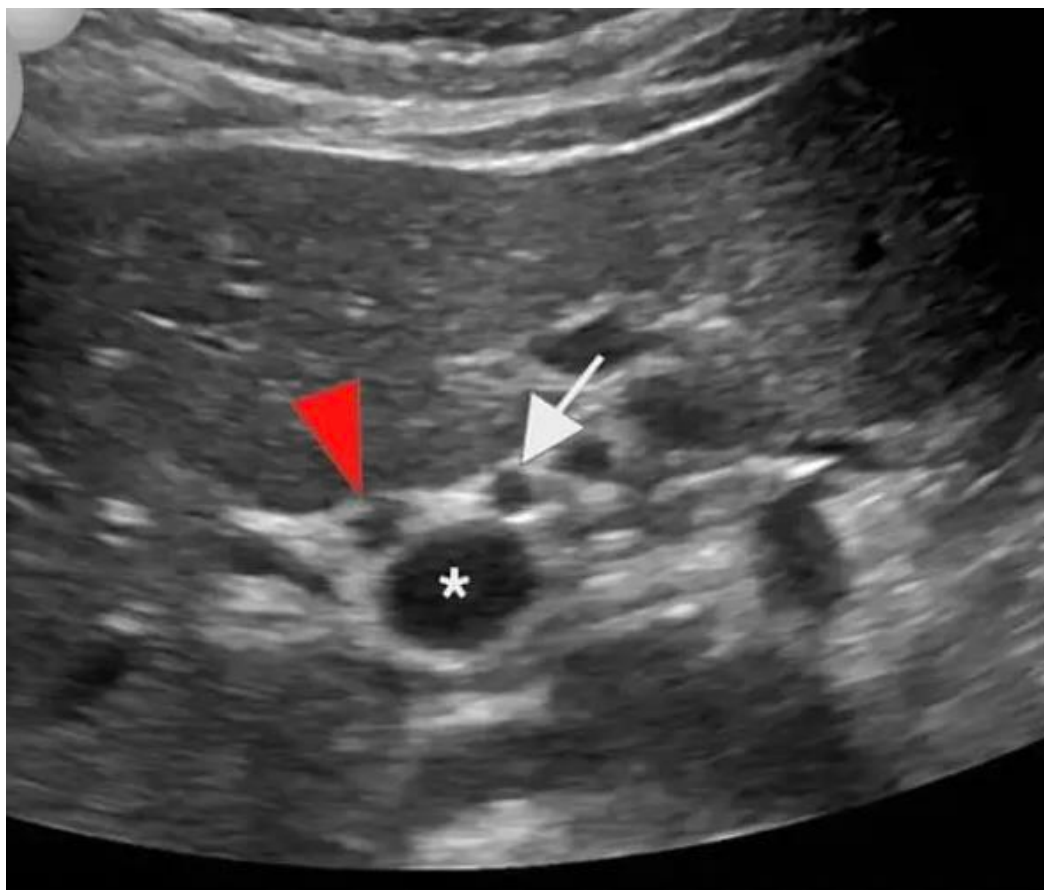

- Mickey mouse sign





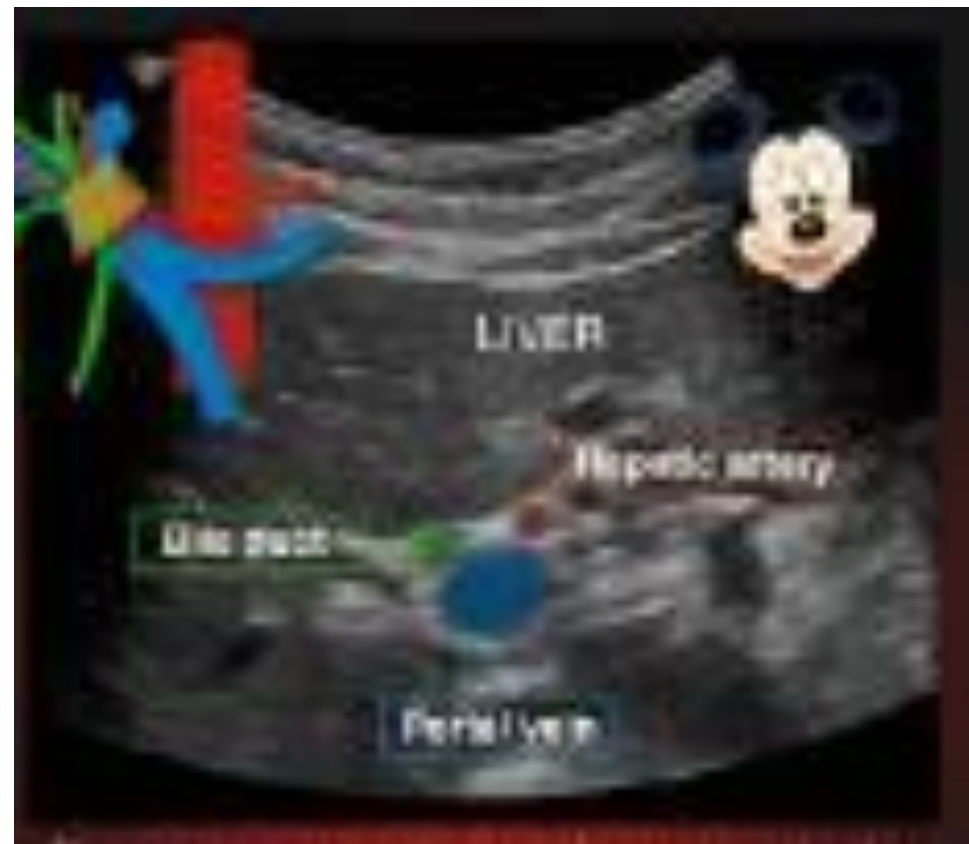

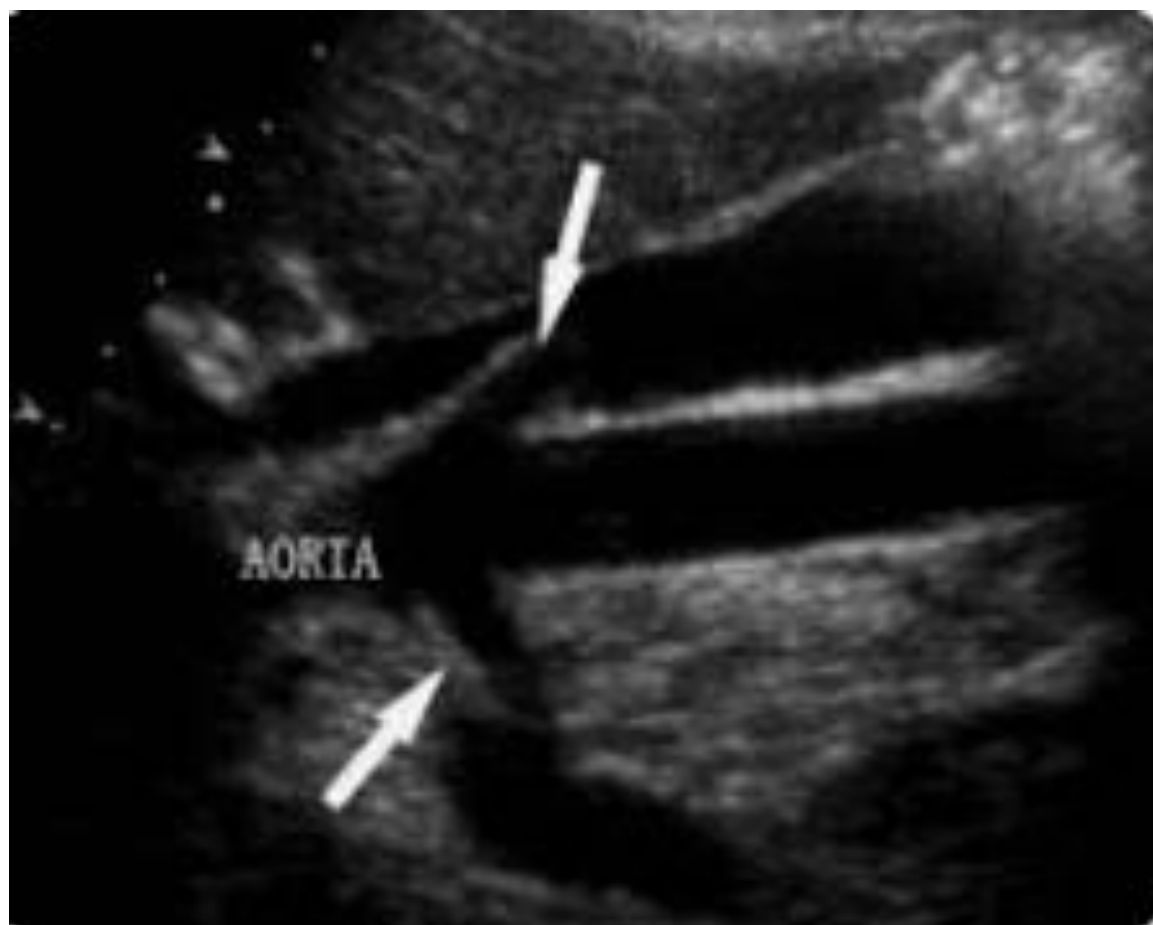

- Banana peel sign
- Origin of bilateral renal arteries